

SHEEP HEART DISSECTION



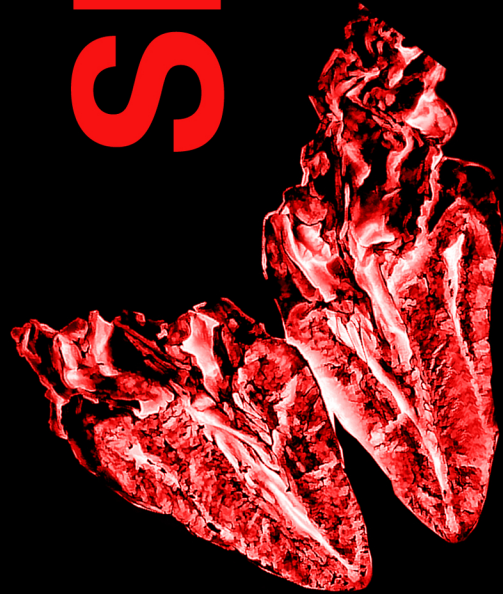

Shirley Chung, BIOL&242, V. SAPUNAR, 01.18.2017, SHEEP HEART

KEY

TV, Tricuspid Valve
 MV, Mitral Valve
 IAS, Interatrial Septum
 IVS, Interventricular Septum
 End, Endocardium
 Myo, Myocardium
 CT+PM, Chordae Tendinae+
 Papillary Muscle

Epi, Epicardium
 RA, Right Atrium
 LA, Left Atrium
 RV, Right Ventricle
 LV, Left Ventricle
 TbC, Trabeculae Carnae
 AV, Aortic Valve
 SVC, Superior Vena Cava
 IVC, Inferior Vena Cava, no pic

